

Amyloid Imaging with AV45 (¹⁸F-florbetapir) in a Cognitively Normal A β PP Duplication Carrier

Laure Saint-Aubert^{a,b,c}, Mélanie Planton^{a,b,d}, Didier Hannequin^e, Jean-François Albucher^{a,b,d},
Marie-Bernadette Delisle^f, Pierre Payoux^{a,g}, Anne Hitzel^{a,g}, Gérard Viillard^{a,b}, Patrice Péran^{a,b},
Dominique Champion^e, Annie Laquerrière^h, Emmanuel J. Barbeau^c, Michèle Puel^{a,b,d},
Nicolas Raposo^{a,b,d}, François Chollet^{a,b,d} and Jérémie Pariente^{a,b,d,*}

^aInserm, Imagerie Cérébrale et Handicaps Neurologiques UMR 825, Toulouse, France

^bUniversitaire de Toulouse, UPS, Imagerie Cérébrale et Handicaps Neurologiques UMR 825, CHU Purpan, Place du Dr Baylac, Toulouse Cedex, France

^cUniversité de Toulouse, UPS, Centre de Recherche Cerveau et Cognition, CNRS, CerCo, Toulouse, France

^dService de Neurologie, Pôle Neurosciences, Centre Hospitalier Universitaire de Toulouse, CHU Purpan, Place du Dr Baylac, Toulouse Cedex, France

^eINSERM U 164, CNR-MAJ, Faculté de Médecine, Rouen; Département de Neurologie, CHU Rouen, Rouen cedex, France

^fService d'Anatomie Pathologique et Histologie-Cytologie, CHU Rangueil-Larrey, Toulouse, INSERM CRCT U1087, Faculté de Médecine Rangueil, UPS, Toulouse, France

^gService de Médecine Nucléaire, Pôle Imagerie, Centre Hospitalier Universitaire de Toulouse, CHU Purpan, Place du Dr Baylac, Toulouse Cedex, France

^hService d'Anatomie et Cytologie Pathologiques, CHU Charles Nicolle, Rouen, France

Accepted 31 October 2011

Abstract. We report the case of a 62-year-old asymptomatic carrier of *A β PP* gene duplication. He was investigated by MRI and the amyloid ligand ¹⁸F-AV45, and compared to Alzheimer's disease patients ($n=11$) and healthy controls ($n=11$). The neuropsychological examination was normal. Cortical thickness and AV45 retention were comparable to Alzheimer's disease patients. *A β PP* duplication was diagnosed because cerebral amyloid angiopathy and Alzheimer's disease pathology were found on the neuropathological examination of his youngest brother, who died at 42 from intracerebral hemorrhage. This is the first description of a pre-symptomatic *A β PP* duplication carrier over 60, despite widespread cerebral amyloid angiopathy, "Alzheimer's like" atrophy, and amyloid deposition.

Keywords: *A β PP* duplication, Alzheimer's disease, amyloid, AV45 PET, cerebral amyloid angiopathy, genetics, MRI

INTRODUCTION

Mutations in the gene encoding the amyloid- β protein precursor (*A β PP*) have been found to cause autosomal dominant amyloid- β ($A\beta$)-related cerebral amyloid angiopathy (CAA) and early onset

*Correspondence to: Jérémie Pariente, Inserm, Imagerie Cérébrale et Handicaps Neurologiques UMR 825, CHU Purpan, Place du Dr Baylac, F-31059 Toulouse Cedex 9, France. Tel.: +33 5 61 77 76 86; Fax: +33 5 61 77 94 43; E-mail: jeremie.pariente@inserm.fr.

Alzheimer's disease (EOAD), by increased production and deposition of amyloid proteins [1]. Duplications of A β PP remain rare in autosomal dominant CAA, exceptional in EOAD without CAA [2, 3], and unknown in sporadic forms of CAA [4]. Patients with A β PP duplication may present with different phenotypes such as EOAD, intracerebral hemorrhage (ICH), Lewy body dementia (LBD), or seizures [2, 3, 5–10]. Remes et al. have shown that Pittsburgh Compound B (¹¹C-PiB) Position emission tomography (PET) examination is a useful tool for detecting *in vivo* amyloid accumulation in patients with A β PP gene duplication [11].

Here we report the case of a man with CAA due to A β PP duplication, who remained asymptomatic at 62 years of age. He underwent a multimodal imaging assessment including amyloid imaging with the novel AV45 ligand. His youngest brother died from an ICH at age 42. A neuropathological examination was performed.

CASE STUDY

II.1, a 62 year-old man (level of education = 11), contacted our team regarding his familial history.

One of his brothers (II.2) and his father (I.1) both died at the age of 54 from ICH. Cognitive decline was diagnosed respectively one year and two years before their deaths (Fig. 1).

In addition, his youngest brother II.4 (41 years old, level of education = 11), was admitted to our department for an ICH related to CAA diagnosed on routine MRI scan according to the Boston criteria [12]. Four months after ICH, II.4's Mini Mental State Examination score was 27/30 and memory functions were normal; only executive impairment was observed (Table 1). II.4 developed seizures and recurrent brain hemorrhages and died at age 42. The microscopic brain examination postmortem found severe CAA associated with amyloid plaques localized in the neocortices and Ammon's horn. A few neurofibrillary tangles, stained by anti-tau antibodies, were seen in the frontal cortex. Immunohistochemistry revealed that vessel deposits and plaques were stained by anti-A β ₄₀ and anti-A β ₄₂ antibodies (Fig. 2). These features confirmed A β -related CAA together with topographically restricted Alzheimer-type lesions [13]. Genetic testing was performed according to the possible familial CAA history. No mutations were found in the A β PP gene. Then a quantitative multiplex PCR of short fluorescent fragments (QMPSF) was performed on A β PP and neighboring genes, and found a 9.7 ± 3.4 Mb-

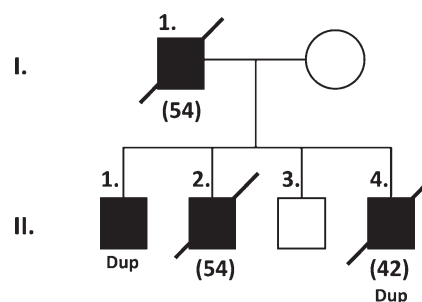

Fig. 1. Pedigree of family. Black filled squares indicate probands with CAA. Crossed out squares indicate deceased individuals. Age at death is indicated in brackets. Confirmed presence of A β PP duplication is indicated by "Dup".

long duplication, including complete duplication of the A β PP gene.

II.1 had neither somatic nor neuropsychological complaints. His relatives did not report any cognitive or behavioral change. A first neuropsychological examination was normal (M0, Table 1). He underwent a first clinical MRI scan that showed numerous cortical and subcortical micro-bleeds on T2* images (BOMBS total score: 403 [14]) (Fig. 3A). Few white matter hyperintensities were observed on FLAIR images. QMPSF found the same A β PP gene duplication as for II.4. Therefore, II.1 appeared to be a clinically asymptomatic carrier of A β PP duplication.

Fourteen months later, he underwent a further comprehensive neuropsychological assessment, 3DT1 structural MRI scan (3T Philips) and florbetapir (¹⁸F-AV45) PET (Truepoint Siemens) in a research study (NIMAD, EudraCT 2008-002727-87A, AFSS-APS A90605-58) approved by the Ethics Committee. PET images were acquired for 20 minutes, 50 minutes after injection of 385MBq of AV45 [15–17]. Eleven pre-demential AD patients [18] (mean age: 72.1 ± 4.8, level of education: 12.1 ± 2.8) and 11 healthy elderly controls (mean age: 68 ± 3.6, level of education: 13.5 ± 3.8) were recruited and underwent the same imaging protocol. II.1, the AD patients, and the control subjects gave their informed consent.

From 3DT1 MRI scans, cortical thickness was measured for all subjects using software previously described [19]. Mean values and standard deviations were obtained in all Brodmann's areas (BA) for the AD patients and the elderly control groups. II.1 was compared to each of them using Z-scores. PET images were whole-brain normalized using AVID's template (<http://www.avidrp.com/>) and smoothed (10 × 10 × 10 mm). Mean and standard deviation

Table 1

Neuropsychological assessment results for II.1 at M=0 and M=14, his brother II.4, the group of 11 sporadic pre-demential AD patients, and the group of 11 healthy controls

	II.4	II.1 M0	II.1 M14	AD patients (n = 11) Mean scores	HC (n = 11) Mean scores
Global functioning					
MMSE	27	NA	24	25	28.5
Memory functions					
Free recall					
RL/RI-16, sum of three free recall	27 (-1.6)	32 (0.5)	27 (-0.7)	9.0 (-2.9)	32.6 (0.5)
RL/RI-16, delayed free recall	10 (-2.2)	12 (-0.1)	10 (-0.8)	3.1 (-3.4)	12.9 (0.9)
Rey memory, score	20 (-0.5)	28 (1.2)	17 (-1.2)	8.3 (-2.8)	19.0 (-0.6)
Cued recall					
RL/RI-16, sum of three total recall	46	42	41	24.1	46.7
RL/RI-16, delayed total recall	16 (0.3)	15 (-0.9)	15 (-0.9)	8.6 (-5.6)	15.8 (0.4)
Recognition					
RL/RI-16, recognition score	16 (0.2)	14 (-2.4)	16 (0.4)	13.3 (-4.9)	16 (0.6)
Executive					
Mental processing speed					
TMT A, time	30 (0.9)	47 (0.3)	51 (0.2)	55 (-0.4)	33.5 (0.7)
Verbal working memory					
WAIS-III digit span, forward	6 (0.2)	5 (-0.9)	5 (-0.9)	5.5 (-0.4)	5.5 (-0.4)
WAIS-III digit span, backward	5 (0.6)	4 (-0.5)	3 (-1.4)	3.8 (-0.4)	4.5 (0.1)
Initiation					
Verbal fluency, letter (P)	22 (0.3)	17 (-0.4)	17 (-0.4)	21.2 (0.1)	22.8 (0.3)
Verbal fluency, Animal category	15 (-2.4)	17 (-1.3)	16 (-1.5)	22.5 (-0.7)	35.5 (0.8)
Planification					
Rey copy	34 (1.1)	36 (2.2)	35 (1.7)	34.4 (1.3)	34.7 (1.5)
Flexibility					
TMT B, time	133 (-1.3)	120 (0.3)	199 (-0.7)	161.5 (-0.6)	87.4 (0.7)
TMT B, errors	1 (-1.5)	1 (-0.6)	1 (-0.6)	0.6 (-0.1)	0.4 (0)
TMT, subtraction score (B errors - A errors)	1 (-1.5)	1 (-0.8)	1 (-0.8)	0.6 (-0.6)	0.4 (-0.1)
Attention					
TMT A, errors	0 (0.3)	0 (0.3)	0 (0.3)	0 (0.2)	0 (0.2)

Abbreviations : M0, Month 0; M14, Month 14; AD, Alzheimer's disease; HC, Healthy controls; NA, Not Available; MMSE, Mini Mental State Examination; RL/RI-16, Free recall/Cued Recall-16, a French equivalent of the Free and Cued Selective Reminding test; TMT, Trail Making Test; WAIS-III, Wechsler Adult Intelligence Scale-III. () indicates standard deviation according to the published norms of the test. Bold values indicate scores below -1.5 standard deviations according to the norms of the tests.

images were obtained for both the AD patients and the control groups, using Statistical Parametric Mapping software (SPM8). II.1 was compared to both groups using Z-scores. All Z-scores below -2 or above 2 were considered as significant.

II.1 remained complaint-free and his relatives did not notice any cognitive or behavioral change. The second cognitive evaluation was normal despite a slight decrease on raw scores (M14, Table 1).

Regarding the structural imaging data, II.1's cortex was thinner than those of controls in numerous locations: right orbito-frontal regions [BA11 (Z = -2.1), BA12 (Z = -2.0)], temporal lobe bilaterally [right: BA34 (Z = -4.9), BA27 (Z = -4.5), BA28 (Z = -3.4), BA20 (Z = -3.0), BA36 (Z = -2.5), BA35 (Z = -2.5); left: BA20 (Z = -2.1), BA36 (Z = -2.1), BA48 (Z = -2.1)], right posterior dorsal cingular cortex [BA31 (Z = -2.1)], and somatosensorial cortex bilat-

erally [right BA02 (Z = -2.2); left BA05 (Z = -2.3)] (Fig. 3B). We found no thickness difference between II.1 and the AD group.

On visual assessment, AV45 uptake was marked in II.1's cortex (Fig. 3C). Compared to the controls, II.1 had widespread higher cortical retention in the frontal lobes (right: Z = 2.2; left: Z = 3.6), the parietal lobes (right: Z = 5.2; left: Z = 5), the temporal lobes (right: Z = 4.6; left: Z = 6.4), the occipital lobes (right: Z = 3.3; left: Z = 5.4), the anterior cingulate (right: Z = 2.6; left: Z = 3.1), the precuneus/posterior cingulate (right: Z = 6.8; left: Z = 10.3), the striatum (right: Z = 2.2; left: Z = 2.5), the cerebellum (right: Z = 3.1; left: Z = 3.8) (Fig. 3D). No Z-score below -2 was found. When compared to the AD group, II.1 showed isolated increased uptake in the right frontal lobe (Z = 2.7). No Z-score below -2 was observed.

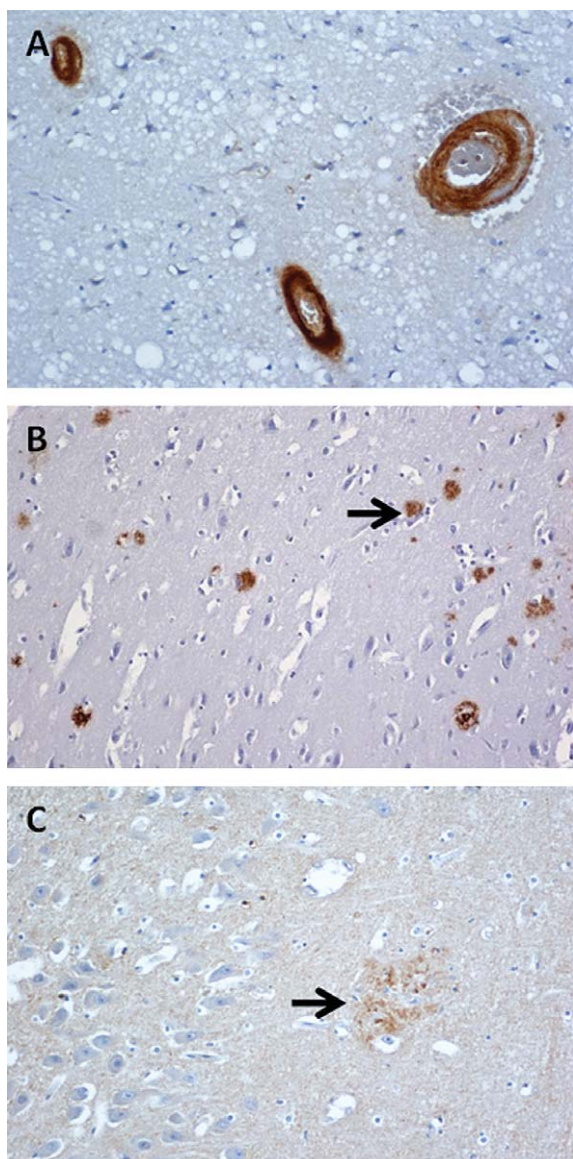

Fig. 2. Brain examination of II.4. A) Vessel walls stained by anti- $A\beta_{40}$ antibody (frontal cortex, $\times 200$); B) Plaques (black arrow) stained by anti- $A\beta_{40}$ antibody (temporal cortex, $\times 200$); C) Plaques (black arrow) stained by anti-tau antibody (hippocampus, $\times 200$).

Twelve months after this assessment, II.1 developed complex bilateral visual seizures sometimes secondarily generalized. At this time, he still had no neuropsychological complaint and was rigorously autonomous in his daily life.

DISCUSSION

We report the case of an $A\beta PP$ duplication carrier who remained asymptomatic after the age of 60.

$A\beta PP$ duplication was initially reported in five families and all the probands showed either AD dementia or dementia associated with ICH before the age of 60 [5, 6]. In these families, the neuropathological examination was the same as in our case II.4. Guyant-Marechal et al. have described different phenotypes of $A\beta PP$ duplication. These included AD, ICH with dementia, seizures with microbleeds, and LBD [8]. Sleegers et al. described a four-generation pedigree with diagnosis of AD, AD and CAA, or LBD [7]. Kasuga et al. investigated two patients with dementia associated with CAA and AD [3]. McNaughton et al. described 5 patients with cognitive impairment and seizures [9]. To the best of our knowledge, II.1 is the first asymptomatic $A\beta PP$ duplication carrier above the age of 60 to be described. The first clinical symptoms in genetic forms of AD usually occur early in the lifetime. Though this absence of symptoms in II.1 could be explained by cognitive reserve, it is hardly plausible since he had a low level of education.

On MRI examination, II.1 showed a fronto-temporo-parietal atrophy compared to a group of controls, and did not differ from sporadic pre-demential AD patients. The method used for cortical thickness measurement appeared to be efficient to discriminate AD subjects from controls [19], suggesting II.1 could be a presymptomatic AD patient. II.1 presented no cardiovascular risk factor as potential cause of brain hemorrhages. Moreover, localizations were typical for CAA.

Amyloid imaging of 2 $A\beta PP$ gene duplication carriers has been performed in only one study using PiB, showing an increased PiB retention in the striatum and in the posterior cingulate for both patients [11]. This striatal retention has also been described in other genetic causes of AD [20, 21]. In our study, we found a higher striatal and posterior cingulate/precuneus AV45 uptake compared to the healthy controls but no difference was found compared to the AD patients group in these regions. In our case, the pattern of amyloid deposition did not differ from classic AD.

Previous studies have shown that *in vivo* amyloid PET is a powerful tool to assess amyloid location, not only in AD [22] but also in sporadic CAA. Johnson et al. suggested that a negative PiB was incompatible with a CAA diagnosis [12, 23]. The binding distribution seems to be different between AD and CAA patients, with higher lobar neocortical PiB uptake in the occipital lobes of patients with CAA [24]. In a recent study, Yates et al. showed that healthy asymptomatic controls with lobar microbleeds had higher PiB uptake than controls without micro-hemorrhage [25]. Our study is the first so far to investigate an

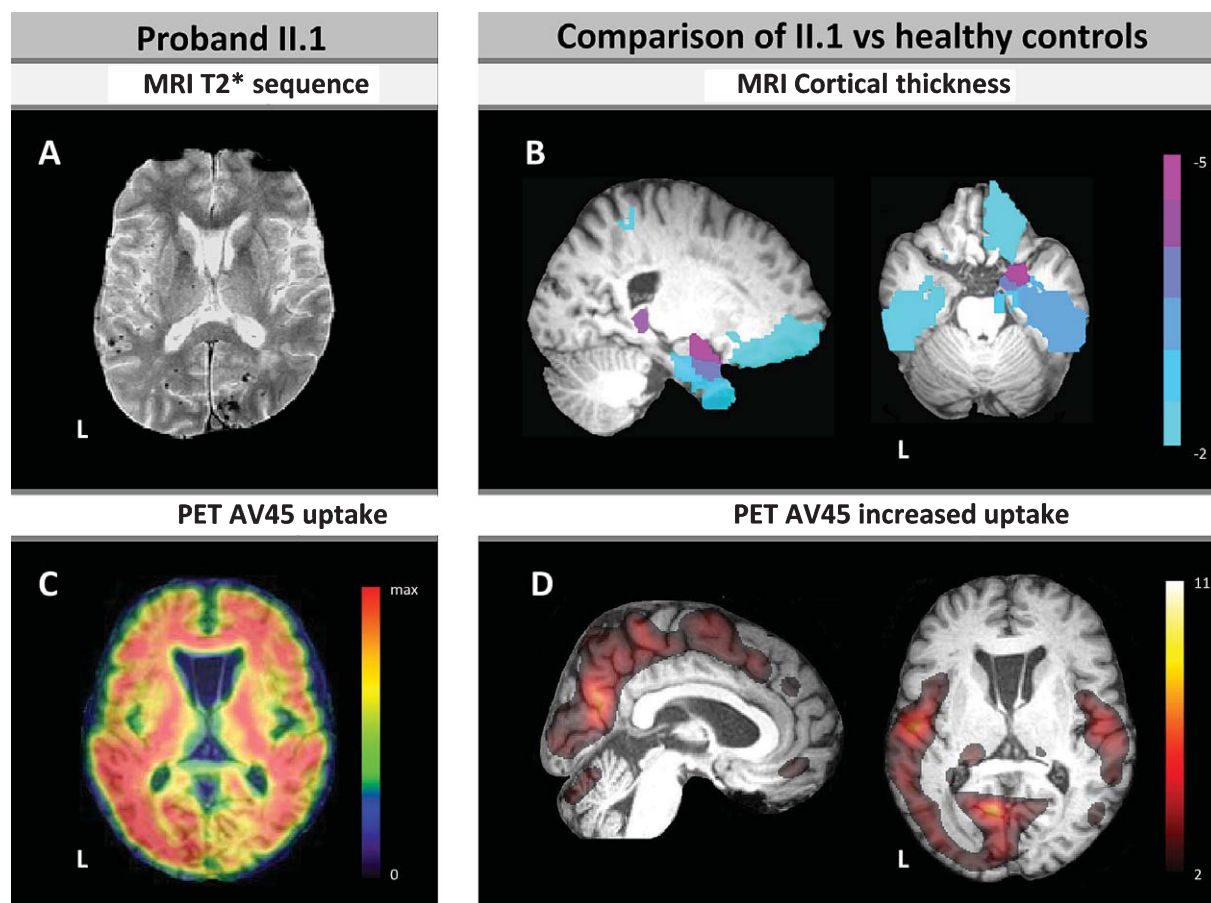

Fig. 3. MRI and AV45-PET imaging. II.1's MRI T2* sequence (A) and AV45–PETscan examination (C). Comparison between II.1 and elderly healthy controls ($n = 11$) for cortical thickness (B) and AV45 uptake (D). II.1's cortical atrophy below -2 standard deviations and his amyloid higher retention above 2 standard deviations are shown. L=Left side.

asymptomatic patient with CAA/AD using the novel AV45 amyloid ligand. This ligand seems to have a good affinity for the amyloid protein as reported in a recent study assessing AD patients before their death with neuropathological confirmation [17]. We report here the case of AV45 uptake in CAA patient.

It has been shown that typical CAA pathology is often found in AD [26]. We can therefore wonder whether amyloid binding studies in AD are specific to diffuse A β , plaques, or vascular A β . In the case of II.1, AV45 probably binds both vascular A β and plaques, and both A β_{40} and A β_{42} . In an *in vitro* study, Lockhart et al. demonstrated that PiB bound both diffuse A β deposits and CAA [27]. They concluded on a low PiB specificity for AD pathology, for both diagnosis and monitoring of progression. Combining amyloid imaging and improved MRI sequences may help to discriminate the amyloid pathologies [28].

Our case illustrates morphological and molecular changes in an asymptomatic patient. Recent studies have shown that, in AD, amyloid deposition starts well before the first symptoms [29, 30] and remains stable throughout the disease [31]. The use of AV45 imaging therefore seems to be a useful tool for *in-vivo* detection of amyloid accumulation in the earliest stages of the disease.

ACKNOWLEDGMENTS

This study was sponsored by the Agence Nationale de la Recherche (ANR-08-JCJC-0040) and Toulouse Hospital (2007 N° 07 306 02). Genetic analyses were supported by a grant from the French Ministry of Health (GMAJ, PHRC 2008/067), to DH and DC.

Authors' disclosures available online (<http://www.j-alz.com/disclosures/view.php?id=1047>).

REFERENCES

- [1] Revesz T, Holton JL, Lashley T, Plant G, Frangione B, Roggiano A, Ghiso J (2009) Genetics and molecular pathogenesis of sporadic and hereditary cerebral amyloid angiopathies. *Acta Neuropathol* **118**, 115-130.
- [2] Blom ES, Viswanathan J, Kilander L, Helisalimi S, Soininen H, Lannfelt L, Ingelsson M, Glaser A, Hiltunen M (2008) Low prevalence of APP duplications in Swedish and Finnish patients with early-onset Alzheimer's disease. *Eur J Hum Genet* **16**, 171-175.
- [3] Kasuga K, Shimohata T, Nishimura A, Shiga A, Mizuguchi T, Tokunaga J, Ohno T, Miyashita A, Kuwano R, Matsumoto N, Onodera O, Nishizawa M, Ikeuchi T (2009) Identification of independent APP locus duplication in Japanese patients with early-onset Alzheimer disease. *J Neurol Neurosurg Psychiatry* **80**, 1050-1052.
- [4] Biffi A, Plourde A, Shen Y, Onofrio R, Smith EE, Frosch M, Prada CM, Gusella J, Greenberg SM, Rosand J (2010) Screening for familial APP mutations in sporadic cerebral amyloid angiopathy. *PLoS One* **5**, e13949.
- [5] Rovelet-Lecrux A, Hannequin D, Raux G, Le Meur N, Laquerriere A, Vital A, Dumanchin C, Feuillet S, Brice A, Vercelletto M, Dubas F, Frebourg T, Campion D (2006) APP locus duplication causes autosomal dominant early-onset Alzheimer disease with cerebral amyloid angiopathy. *Nat Genet* **38**, 24-26.
- [6] Cabrejo L, Guyant-Marechal L, Laquerriere A, Vercelletto M, De la Fourniere F, Thomas-Anterion C, Verny C, Letournel F, Pasquier F, Vital A, Checler F, Frebourg T, Campion D, Hannequin D (2006) Phenotype associated with APP duplication in five families. *Brain* **129**, 2966-2976.
- [7] Sleegers K, Brouwers N, Gijssels I, Theuns J, Goossens D, Wauters J, Del-Favero J, Cruts M, van Duijn CM, Van Broeckhoven C (2006) APP duplication is sufficient to cause early onset Alzheimer's dementia with cerebral amyloid angiopathy. *Brain* **129**, 2977-2983.
- [8] Guyant-Marechal I, Berger E, Laquerriere A, Rovelet-Lecrux A, Viennet G, Frebourg T, Rumbach L, Campion D, Hannequin D (2008) Intrafamilial diversity of phenotype associated with app duplication. *Neurology* **71**, 1925-1926.
- [9] McNaughton D, Knight W, Guerreiro R, Ryan N, Lowe J, Poulter M, Nicholl DJ, Hardy J, Revesz T, Rossor M, Collinge J, Mead S (2012) Duplication of amyloid precursor protein (APP), but not prion protein (PRNP) gene is a significant cause of early onset dementia in a large UK series. *Neurobiol Aging*, 33, 426.e13-21.
- [10] Rovelet-Lecrux A, Frebourg T, Tuominen H, Majamaa K, Campion D, Remes AM (2007) APP locus duplication in a Finnish family with dementia and intracerebral haemorrhage. *J Neurol Neurosurg Psychiatry* **78**, 1158-1159.
- [11] Remes AM, Laru L, Tuominen H, Aalto S, Kemppainen N, Mononen H, Nagren K, Parkkola R, Rinne JO (2008) Carbon 11-labeled pittsburgh compound B positron emission tomographic amyloid imaging in patients with APP locus duplication. *Arch Neurol* **65**, 540-544.
- [12] Knudsen KA, Rosand J, Karluk D, Greenberg SM (2001) Clinical diagnosis of cerebral amyloid angiopathy: Validation of the Boston criteria. *Neurology* **56**, 537-539.
- [13] Heyman A, Fillenbaum GG, Mirra SS (1990) Consortium to Establish a Registry for Alzheimer's Disease (CERAD): clinical, neuropsychological, and neuropathological components. *Aging (Milano)* **2**, 415-424.
- [14] Cordonnier C, Potter GM, Jackson CA, Doubal F, Keir S, Sudlow CL, Wardlaw JM, Al-Shahi Salman R (2009) Improving interrater agreement about brain microbleeds: development of the Brain Observer MicroBleed Scale (BOMBS). *Stroke* **40**, 94-99.
- [15] Choi SR, Golding G, Zhuang Z, Zhang W, Lim N, Hefti F, Benedum TE, Kilbourn MR, Skovronsky D, Kung HF (2009) Preclinical properties of 18F-AV-45: a PET agent for Abeta plaques in the brain. *J Nucl Med* **50**, 1887-1894.
- [16] Lin KJ, Hsu WC, Hsiao IT, Wey SP, Jin LW, Skovronsky D, Wai YY, Chang HP, Lo CW, Yao CH, Yen TC, Kung MP (2010) Whole-body biodistribution and brain PET imaging with [18F]AV-45, a novel amyloid imaging agent—a pilot study. *Nucl Med Biol* **37**, 497-508.
- [17] Clark CM, Schneider JA, Bedell BJ, Beach TG, Bilker WB, Mintun MA, Pontecorvo MJ, Hefti F, Carpenter AP, Flitter ML, Krautkramer MJ, Kung HF, Coleman RE, Doraiswamy PM, Fleisher AS, Sabbagh MN, Sadowsky CH, Reiman EP, Zehntner SP, Skovronsky DM (2011) Use of florbetapir-PET for imaging beta-amyloid pathology. *JAMA* **305**, 275-283.
- [18] Dubois B, Feldman HH, Jacova C, Dekosky ST, Barberger-Gateau P, Cummings J, Delacourte A, Galasko D, Gauthier S, Jicha G, Meguro K, O'Brien J, Pasquier F, Robert P, Rossor M, Salloway S, Stern Y, Visser PJ, Scheltens P (2007) Research criteria for the diagnosis of Alzheimer's disease: Revising the NINCDS-ADRDA criteria. *Lancet Neurol* **6**, 734-746.
- [19] Querbes O, Aubry F, Pariente J, Lotterie JA, Demonet JF, Duret V, Puel M, Berry I, Fort JC, Celsis P (2009) Early diagnosis of Alzheimer's disease using cortical thickness: impact of cognitive reserve. *Brain* **132**, 2036-2047.
- [20] Klunk WE, Price JC, Mathis CA, Tsopelas ND, Lopresti BJ, Ziolkowski SK, Bi W, Hoge JA, Cohen AD, Ikonomic MD, Saxton JA, Snitz BE, Pollen DA, Moonis M, Lippa CF, Swearer JM, Johnson KA, Rentz DM, Fischman AJ, Aizenstein HJ, DeKosky ST (2007) Amyloid deposition begins in the striatum of presenilin-1 mutation carriers from two unrelated pedigrees. *J Neurosci* **27**, 6174-6184.
- [21] Koivunen J, Verkkoniemi A, Aalto S, Paetau A, Ahonen JP, Viitanen M, Nagren K, Rokka J, Haaparanta M, Kalimo H, Rinne JO (2008) PET amyloid ligand [11C]PIB uptake shows predominantly striatal increase in variant Alzheimer's disease. *Brain* **131**, 1845-1853.
- [22] Klunk WE, Engler H, Nordberg A, Wang Y, Blomqvist G, Holt DP, Bergstrom M, Savitcheva I, Huang GF, Estrada S, Ausen B, Debnath ML, Barletta J, Price JC, Sandell J, Lopresti BJ, Wall A, Koivisto P, Antoni G, Mathis CA, Langstrom B (2004) Imaging brain amyloid in Alzheimer's disease with Pittsburgh Compound-B. *Ann Neurol* **55**, 306-319.
- [23] Johnson KA, Gregas M, Becker JA, Kinnecorn C, Salat DH, Moran EK, Smith EE, Rosand J, Rentz DM, Klunk WE, Mathis CA, Price JC, Dekosky ST, Fischman AJ, Greenberg SM (2007) Imaging of amyloid burden and distribution in cerebral amyloid angiopathy. *Ann Neurol* **62**, 229-234.
- [24] Ly JV, Donnan GA, Villemagne VL, Zavala JA, Ma H, O'Keefe G, Gong SJ, Gunawan RM, Saunders T, Ackerman U, Tochon-Danguy H, Churilov L, Phan TG, Rowe CC (2010) 11C-PIB binding is increased in patients with cerebral amyloid angiopathy-related hemorrhage. *Neurology* **74**, 487-493.
- [25] Yates PA, Sirisriro R, Villemagne VL, Farquharson S, Masters CL, Rowe CC (2011) Cerebral microhemorrhage and brain beta-amyloid in aging and Alzheimer disease. *Neurology* **77**, 48-54.
- [26] Jellinger KA (2002) Alzheimer disease and cerebrovascular pathology: an update. *J Neural Transm* **109**, 813-836.
- [27] Lockhart A, Lamb JR, Osredkar T, Sue LI, Joyce JN, Ye L, Libri V, Leppert D, Beach TG (2007) PIB is a non-specific

- imaging marker of amyloid-beta (A) peptide-related cerebral amyloidosis. *Brain* **130**, 2607.
- [28] Dierksen GA, Skehan ME, Khan MA, Jeng J, Nandigam RN, Becker JA, Kumar A, Neal KL, Betensky RA, Frosch MP, Rosand J, Johnson KA, Viswanathan A, Salat DH, Greenberg SM (2010) Spatial relation between microbleeds and amyloid deposits in amyloid angiopathy. *Ann Neurol* **68**, 545-548.
- [29] Aisen PS, Petersen RC, Donohue MC, Gamst A, Raman R, Thomas RG, Walter S, Trojanowski JQ, Shaw LM, Beckett LA, Jack CR Jr, Jagust W, Toga AW, Saykin AJ, Morris JC, Green RC, Weiner MW (2010) Clinical Core of the Alzheimer's Disease Neuroimaging Initiative: Progress and plans. *Alzheimers Dement* **6**, 239-246.
- [30] Jack CR Jr, Lowe VJ, Weigand SD, Wiste HJ, Senjem ML, Knopman DS, Shiung MM, Gunter JL, Boeve BF, Kemp BJ, Weiner M, Petersen RC (2009) Serial PIB and MRI in normal, mild cognitive impairment and Alzheimer's disease: Implications for sequence of pathological events in Alzheimer's disease. *Brain* **132**, 1355-1365.
- [31] Kemppainen NM, Aalto S, Wilson IA, Någren K, Helin S, Brück A, Oikonen V, Kailajärvi M, Scheinin M, Viitanen M (2007) PET amyloid ligand [11C] PIB uptake is increased in mild cognitive impairment. *Neurology* **68**, 1603.